

# Squamous Cell Carcinoma with Pseudo-glandular Features Arising in an Epidermal Cyst: A Diagnostic Pitfall

Sneha Jawalkar<sup>1</sup>, Priyanka PVNLN<sup>1,\*</sup>, Aravind V. Patil<sup>1</sup>, Surekha B. Hippargi<sup>1</sup>

<sup>1</sup>Shri B M Patil Medical College, Hospital and Research Centre, BLDE (Deemed to be University), Vijayapura, Karnataka, India

\*Correspondence: priyanka.prakhya@gmail.com

### DOI

[10.21276/apalm.3604](https://doi.org/10.21276/apalm.3604)

### Article History

Received: 26-05-2025

Revised: 04-07-2025

Accepted: 08-07-2025

Published: 30-07-2025

### How to cite this article

Jawalkar S, PVNLN P, Patil AV, Hippargi SB. Squamous Cell Carcinoma with Pseudo-glandular Features Arising in an Epidermal Cyst: A Diagnostic Pitfall. *Ann Pathol Lab Med.* 2027;12(7):C83-C87.

### Copyright



This work is licensed under the [Creative Commons Attribution 4.0 License](https://creativecommons.org/licenses/by/4.0/). Published by Pacific Group of e-Journals (PaGe).

### Abstract

Epidermal cysts are benign lesions that develop at various sites on the body. They are usually present on face, trunk, scalp, and back regions. Transformation of a benign epidermal cyst to malignant cyst is rare. The likelihood of an epidermal cyst transforming into squamous cell carcinoma is between 0.011% and 0.045%. A 55-year-old female presented with swelling in intergluteal cleft region that persisted for four years, with sudden increase in size and a discharging sinus for last two months. Clinical diagnosis of infected dermoid cyst was made and surgical excision was done. The specimen was subjected to histopathological analysis. Grossly noted a partially skin covered, globular, grey white cystic structure measuring 12x7cm. Microscopy, a diagnosis of Squamous Cell Carcinoma with a Pseudo-Glandular Pattern originating from an epidermal cyst was established. Immunohistochemical analysis ruled out glandular differentiation by showing negativity for markers CEA and CK 7. Epidermal cysts represent the most prevalent non-neoplastic cystic lesions encountered on the body. However, the occurrence of malignant transformation in these cysts is exceedingly rare, with only a limited number of cases documented in the literature. Clinicians should consider the possibility of malignant change in instances of longstanding cysts or when there are notable alterations in size, the presence of pain, ulceration, or discharge. This case illustrates the significance of conducting a comprehensive pathological examination of obtained specimen to verify the presence of malignant transformation, particularly in instances where there has been a recent alteration in its gross morphology.

**Keywords:** Intergluteal region; epidermal cyst; discharging sinus; Squamous cell carcinoma

### Introduction

Epidermal cysts comprise 85-90% of all excised skin cysts; they are usually small, slow-growing, asymptomatic and benign. [1, 2] The most common sites for developing epidermal cysts are the face, neck, trunk, and scalp. [2] It is reported that various malignancies have developed from epidermal cysts. The development of true squamous cell carcinoma (SCC) from an existing epidermal cyst is rare, with an occurrence rate ranging from 0.011% to 0.045%. [1] Here, we discuss a case of squamous cell carcinoma that originated from an epidermal cyst located in the intergluteal cleft region.

## Case Report

**Case history:** A woman in her mid-50s came to the hospital with swelling over the intergluteal region from four years, slow-growing and gradual in onset, also accompanied by the development of a draining sinus over last two months. There is no significant history related to trauma or iatrogenic injury.

**Local examination:** The swelling was 10x10cm, non-tender, cystic, and non-translucent, with a draining sinus noted in the centre of the swelling. All other patient's parameters were found to be within the normal range.

**Surgery:** A clinical diagnosis of an infected dermoid cyst was made, which was excised and sent for histopathological study.

### Histopathological examination

On gross, a partially skin-covered globular grey-white cystic structure measuring 12x7cm, with skin flap measuring 6x4.5cm; on cut open, the inner surface was irregular grey-white with rough areas. Thickness of the cyst wall was 0.2cm to 0.8 cm (Figure 1). Microscopic examination demonstrated the presence of a cyst wall characterized by a lining of lamellated keratin



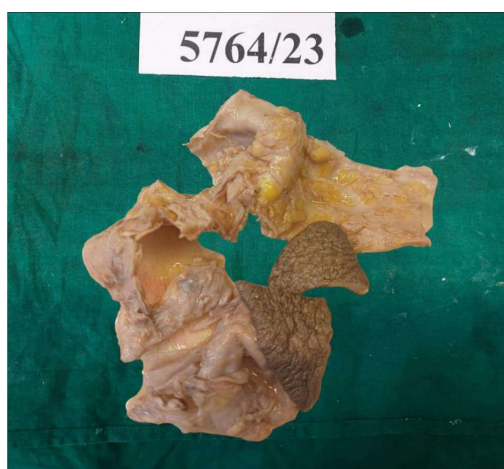

**Figure 1:** A gross image of the specimen: Partially skin covered, already cut open globular grey white cystic structure – 12x7cm, cut section – grey white rough areas noted.

and a stratified squamous epithelium with prominent granular layer. At one focus, the cyst wall lining epithelium showed hyperplasia and dysplastic features with invasion into the underlying tissue (Figure 2). The tumor cells were arranged in

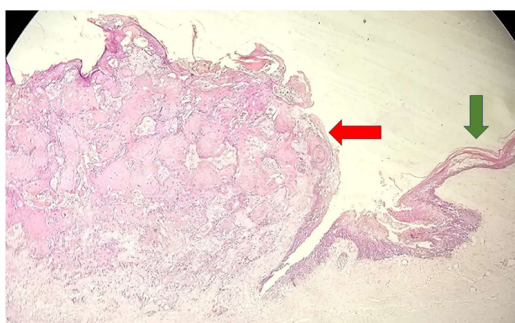

**Figure 2:** Microscopic image – 100x H&E: Cyst wall lined by normal epithelium (green arrow) and tumor tissue (red arrow).

lobules and nests with intercellular bridges and keratin pearls, which are characteristic features of squamous cell carcinoma. A few cells showed a glandular pattern with vacuolated cells, causing a dilemma between adenosquamous and squamous cell carcinoma with pseudoglandular pattern (Figure 3). Immunohistochemical analysis showed strong positivity for squamous epithelium markers cytokeratin (CK) 5, 6 (Figure 4) and P40 (Figure 5) and showed negativity for glandular markers carcinoembryonic antigen (CEA) and cytokeratin (CK) 7 (Figure 6), which ruled out glandular differentiation.

A final diagnosis of squamous cell carcinoma in an epidermal cyst was made.

Patient underwent a wide local excision and the margins were free on histopathological examination.



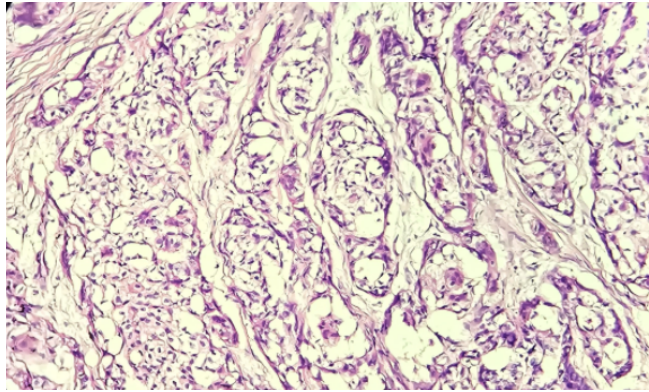

**Figure 3:** Microscopic image – 100x H&E: Tumor tissue arranged in pseudo-glandular pattern.



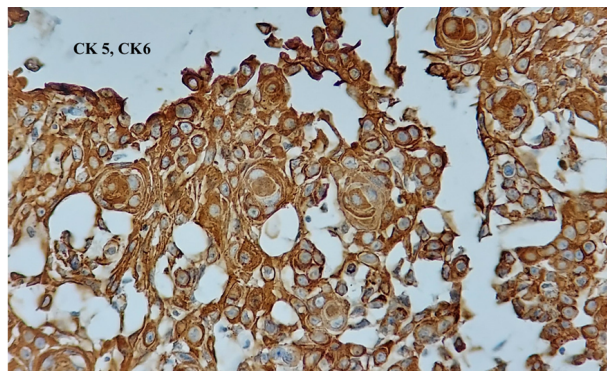

**Figure 4:** Microscopic image – 200x: IHC markers CK5 & CK6 for squamous differentiation showing diffuse intense cytoplasmic positivity.



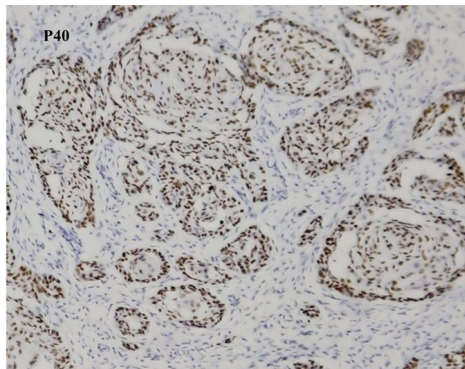

**Figure 5:** Microscopic image – 200x: IHC marker P40 for squamous differentiation showing diffuse intense nuclear positivity.



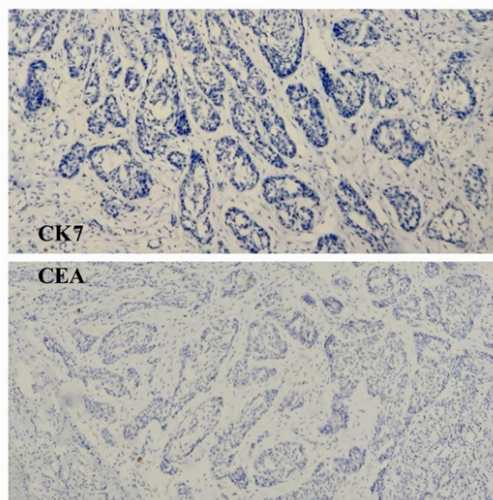

**Figure 6:** Microscopic image – 400x: IHC markers CK7 & CEA for glandular differentiation – negative.

## Discussion

Epidermoid cysts (ECs) represent the most prevalent type of cutaneous cysts, and are also known as keratin cysts, epidermal cysts, epidermal inclusion cysts, and infundibular cysts. [3] Cruveilhier initially identified the epidermoid cyst as "tumors

perlees" in 1835. [4]. These cysts are characteristically lined by stratified squamous epithelium with prominent granular layer, and the lumen of the cyst produces lamellated keratin. [5]

The scalp, head, neck, face, trunk, and extremities are the most common locations for sebaceous glands and hair-bearing skin, and these areas are typically affected by epidermal cysts. [5] Unusual sites reported in other studies include the sublingual, parotid glands, thymus, breast, spleen, bones, subungual region, palms, soles, elbows, buttocks, scrotum, penis, vulva, perineal areas, and other locations. The cause of epidermal cysts over these unusual sites is primarily due to trauma or iatrogenic injuries. [1, 2, 4]

Epidermal cysts can develop at any age and are often tiny, asymptomatic, and slow-growing. They frequently appear as a skin nodule or swelling. [2] On examination, they are firm to hard in consistency. Cystic lesions move in all planes of the dermis when palpated, leading to a wide range of differentials, including neurofibromatosis, neuromas, lipomas, fibromas, sebaceous cysts, dermatomal cysts, trichilemmal cysts, pilonidal sinus, schwannoma, lipomas, steatocystoma, and cutaneous symptoms of Gardner's syndrome. [4]

Epidermoid cysts are usually benign and rarely can transform into malignancy. Lopez-Rios et al. were the first to document the malignant conversion of epidermoid cysts. A range of malignancies like squamous cell carcinoma (SCC), basal cell carcinoma, Merkel cell carcinoma, Bowen disease, Paget disease, malignant melanoma, and mycosis fungoides can occur in epidermal cysts. SCC is the most common, with an incidence rate of 0.011%–0.045%. [3, 4]

Frank et al. conducted a study involving various cases of squamous cell carcinoma (SCC) originating from epidermal cysts. Their findings were that the head and neck region was the most prevalent site for SCC associated with epidermal cysts, accounting for 54.8% of cases. The average age at diagnosis was 61.8 years, with a range from 28 to 96 years, and a notable male predominance of 69.0%. The mean diameter of the affected epidermal cysts was recorded at five centimetres, with a range of 0.7 to 20 centimetres. Additionally, the mean duration from the appearance of the cyst to diagnosis was approximately 92.6 months, with a range of 0.5 to 480 months. Common presenting symptoms included rapid enlargement of the cyst (48.6%), changes in the overlying skin such as erythema, ulceration, or drainage (38.2%) and pain (24.2%). [6]

Squamous cell carcinoma occurs due to a gradual process of long-lasting intraepidermal dysplasia. [7, 8] The pathogenesis of malignant change in epidermal cysts is unknown. According to previous studies conducted by Frank et al. and Zwald et al., there are a few factors that can be responsible for the malignant formation of epidermal cysts, like the use of tobacco, male gender, lesions with prolonged duration, chronic irritation, actinic damage, recurrent infection, repeated trauma, chronic sunlight exposure, advanced age, immunosuppression, and HPV infection. Chronic inflammation can cause damage to cells lining the cyst, leading to dysplastic changes, which, on further irritation, may even lead to malignant changes. Signs that lead to suspicion of malignancy in epidermal cysts include an increase in size, change in consistency from cystic to firm, ulceration, pain, discharge, and bleeding. [5, 6, 7]

Epidermoid cyst is usually diagnosed clinically without necessitating any radiological investigation. According to a study by Rajendran R et al., in cases with clinical dilemma, imaging is performed to delineate epidermal cysts. [2]

Ultrasound offers the benefits of being affordable, repeatable, and convenient, with a diagnostic accuracy of 95.4%. The typical ultrasonographical features of benign epidermal cysts are round cystic avascular masses with well-determined edges and an "onion-like" appearance in dermis and subcutaneous tissue. Also, back acoustic amplification and lateral shadow phenomenon can be seen. They show solid areas and increased vascularity within the cyst when harbouring malignancy. [4] Although not routinely advised in benign cases, CT scans are essential in clinical investigations when malignancy is suspected. The image shows a clearly defined mass with varying density, indicating the presence of keratin and fat, which may undergo calcification. It may show extensions into adjacent structures in cases of malignancy. [4]

Simple excision is the choice for treating benign epidermal cysts. Radical excision with a proper margin is the choice for treating malignant cysts. During the excision of the cyst, there should be no spillage of contents into surrounding areas, as it prevents and decreases the intensity of inflammation, which occurs in the postoperative phase, thus allowing an enhanced recovery at the surgical site. [2] Tumor depth and metastasis are important factors that determine the recurrence. Squamous cell carcinomas can recur at a rate of 2.2-11% with 80-90% of the tumors recurring in the first two to five years of surgery. Wide surgical excision with free margins would lower the risk of recurrence. [9]

Histopathology is the key to confirming malignancy in epidermal cysts, as it aids in picking up the features that are suggestive of malignancy, such as atypia, perineural invasion, and an infiltrative growth pattern in prolonged or symptomatic lesions. [3] The microscopy of a benign epidermal cyst shows features like keratinized stratified squamous epithelium lining, a prominent granular layer, lumen consists lamellated keratin and sebaceous material. In a study by Hoang VT et al., the cyst showed cholesterol crystals, forming foreign-body granuloma and chronic inflammation. [4]

In a study done by Cancelo P et al., the microscopic features of a cyst undergoing malignant transformation showed lumen filled with laminated keratin, and dispersed islands of severely atypical neoplastic squamous epithelium arranged in small nests or sheets with an infiltrative growth pattern, absence of intracellular bridges, pleomorphism, marked nuclear irregularity,

nuclear hyperchromasia, and increased mitotic figures. [1]

Spindle cell SCC, basaloid SCC, verrucous SCC, adenoid SCC, papillary SCC, lymphoepithelial carcinoma, pseudovascular SCC, and adenosquamous carcinoma are different histological variants of SCC. The adenoid/pseudoglandular SCC is characterised by a glandular pattern and mimics adenocarcinoma. Diagnosing such an entity can be difficult if not supported by IHC. If the glandular markers like CK 7 and CEA are positive in such cases, then further evaluation for primary or metastatic adenocarcinoma is warranted. Some authors have reported an aggressive behaviour of pseudoglandular SCC than conventional SCC. [10]

In the current study, as well as in the study by Al-Zawi *et al.*, immunohistochemistry demonstrated CK5/6, a cytokeratin marker which, when combined with p40 positivity, helps to confirm squamous origin and to differentiate it from tumors of other origin. [1] Metastasis of the SCC that develops within a cyst to distant sites is rare. It usually metastasizes to regional lymph nodes and lungs, which are cured by surgical excision.

The genetic elements involved in the pathogenesis of squamous cell carcinoma encompass the epidermal growth factor receptor (*EGFR*) and fibroblast growth factor receptors (*FGFRs*), both of which are tyrosine kinase receptors, as well as the *RAS/MAPK* and *PI3K* signalling pathways, and cell cycle regulatory genes, specifically *CDKN2A/RB1* and *TP53*. [11]

## Conclusion

Epidermal cysts are typically classified as benign lesions; however, there exists a rare possibility for transformation into malignancy, predominantly into squamous cell carcinoma (SCC). This risk underscores the importance of a thorough pathological evaluation, particularly in cases presenting with recent changes in size or appearance, atypical locations, or recurrent infections that fail to respond to treatment.

**Acknowledgements:** None

**Funding:** None

**Competing Interests:** None declared

**Informed consent:** Written and Informed consent was obtained from the patient.

**Statement of human and animal rights:** Not Applicable.

## References

1. Al-Zawi AS, Memon S, Shah A, Eldruki S, Tan E, Alowami SO. A squamous cell carcinoma arising from scrotal epidermal cyst. A case report and review of 94 cases from the world literature. *Nowotwory. Journal of Oncology.* 2019;69(3-4):150-6.
2. Rajendran R, Dighe SP, Rajendran Jr R. A giant epidermal cyst in the gluteal region: A case report. *Cureus.* 2023;15(1).
3. Kim T, Kim J, Choi J, Jo T, Lee HW, Jeong W. Squamous cell carcinoma arising from a long-standing epidermoid cyst of the back. *Archives of Aesthetic Plastic Surgery.* 2020;26(3):114-7.
4. Wu P, Wang C, Jiang Y, Zhang Z, Gao J, Fan Z. Diagnosis and therapy of giant epidermoid double cysts with infection on the buttock: A case report and literature review. *Medicine.* 2024;103(6):e37193.
5. Haidari M, Saadaat R, Malakzai HA, Abdul-Ghafar J. Squamous cell carcinoma arising in an epidermal cyst of urinary bladder associated with vesicolithiasis: A case report and review of the literature. *International Journal of Surgery Case Reports.* 2021;85:106290.
6. Frank E, Macias D, Hondorp B, Kerstetter J, Inman JC. Incidental squamous cell carcinoma in an epidermal inclusion cyst: A case report and review of the literature. *Case Reports in Dermatology.* 2018;10(1):61-8.
7. Fukui M, Kakudo N, Morimoto N, Hihara M, Masuoka H, Kusumoto K. Squamous cell carcinoma arising from an epidermal cyst of the buttock: A case report. *Eplasty.* 2019;19:ic18.
8. Fania L, Didona D, Di Pietro FR, Verkhovskaia S, Morese R, Paolino G, Donati M, Ricci F, Coco V, Ricci F, Candi E. Cutaneous squamous cell carcinoma: From pathophysiology to novel therapeutic approaches. *Biomedicines.* 2021;9(2):171.
9. Tang MP, Nguyen TT, Le HT, Nguyen HQ, Tran NM, Le MH, Tang MP, Nguyen TB, Nguyen HQ. Challenging recurrence and management of squamous cell carcinoma in the calcaneal region: A case report. *Cureus.* 2024;16(4).
10. Dhekial R, Bezbaruah R, Choudhury A, Das A, Gupta S. Pseudovascular squamous cell carcinoma of the buccal mucosa—a rare case report and review of literature. *ecancermedicalscience.* 2024;18:1802.
11. Dotto GP, Rustgi AK. Squamous cell cancers: A unified perspective on biology and genetics. *Cancer cell.* 2016;29(5):622-37.